











Herpes Simplex Virus Infection

Pearls

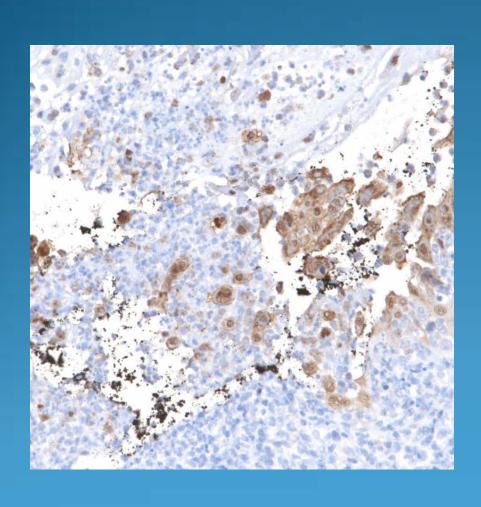

- Intraepidermal blister
 with acantholytic cells
 showing multinucleation
 and chromatin
 margination
- Occasionally follicular and eccrine duct involvement
- Confirm with IHC to HSV I and II